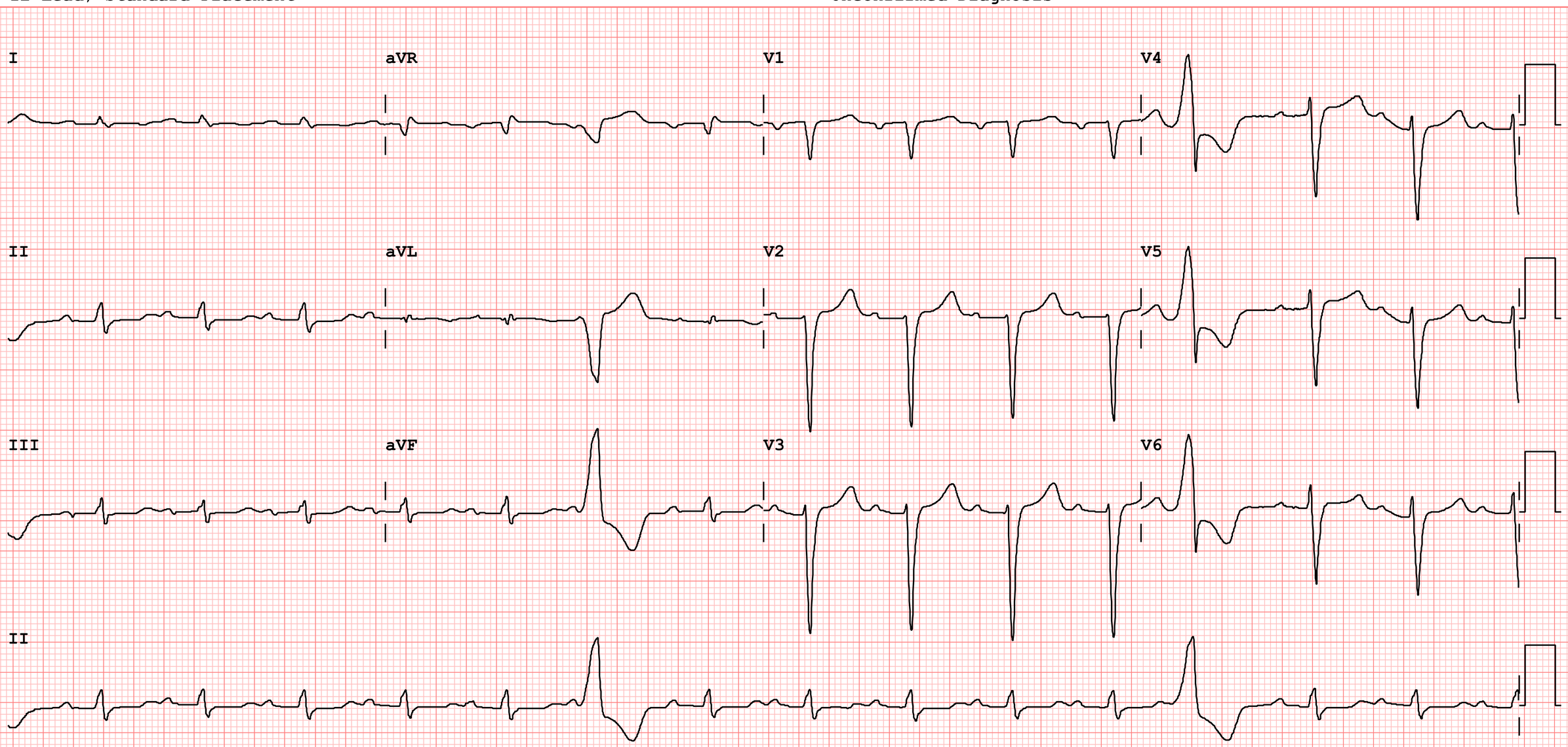
PONUGOTI PARI PURNA CHARY 06/09/2024 14:27:29

71 Years Male SRINIVASA HEART CENTRE,HNK,WGL.

Rate	89	. SINUS RHYTHM	normal P axis, V-rate 50- 99
RR	674	. MULTIPLE VENTRICULAR PREMATURE COMPLEXES	V complexes w/ short R-R intervls
PR	235	. PROLONGED PR INTERVAL	PR >220, V-rate 50- 90
QRSD	120	. PROBABLE LEFT ATRIAL ENLARGEMENT	P >50mS, <-0.10mV V1
QT	413	. NONSPECIFIC INTRAVENTRICULAR CONDUCTION DELAY	QRSd >115mS, not LBBB/RBBB
QTcB	503	. NONSPECIFIC T ABNORMALITIES, LATERAL LEADS	T <-0.10mV, I aVL V5 V6
QTcF	471	. ST ELEVATION, CONSIDER LATERAL INJURY	ST >0.10mV, I aVL V5 V6
--AXIS--			
P	40		
QRS	38		
T	114		

- ABNORMAL ECG -

12 Lead; Standard Placement Unconfirmed Diagnosis



Device: Speed: 25 mm/sec Limb: 10 mm/mV Chest: 10.0 mm/mV F 60~ 0.15-150 Hz 100B CL? P?